Fig. 1



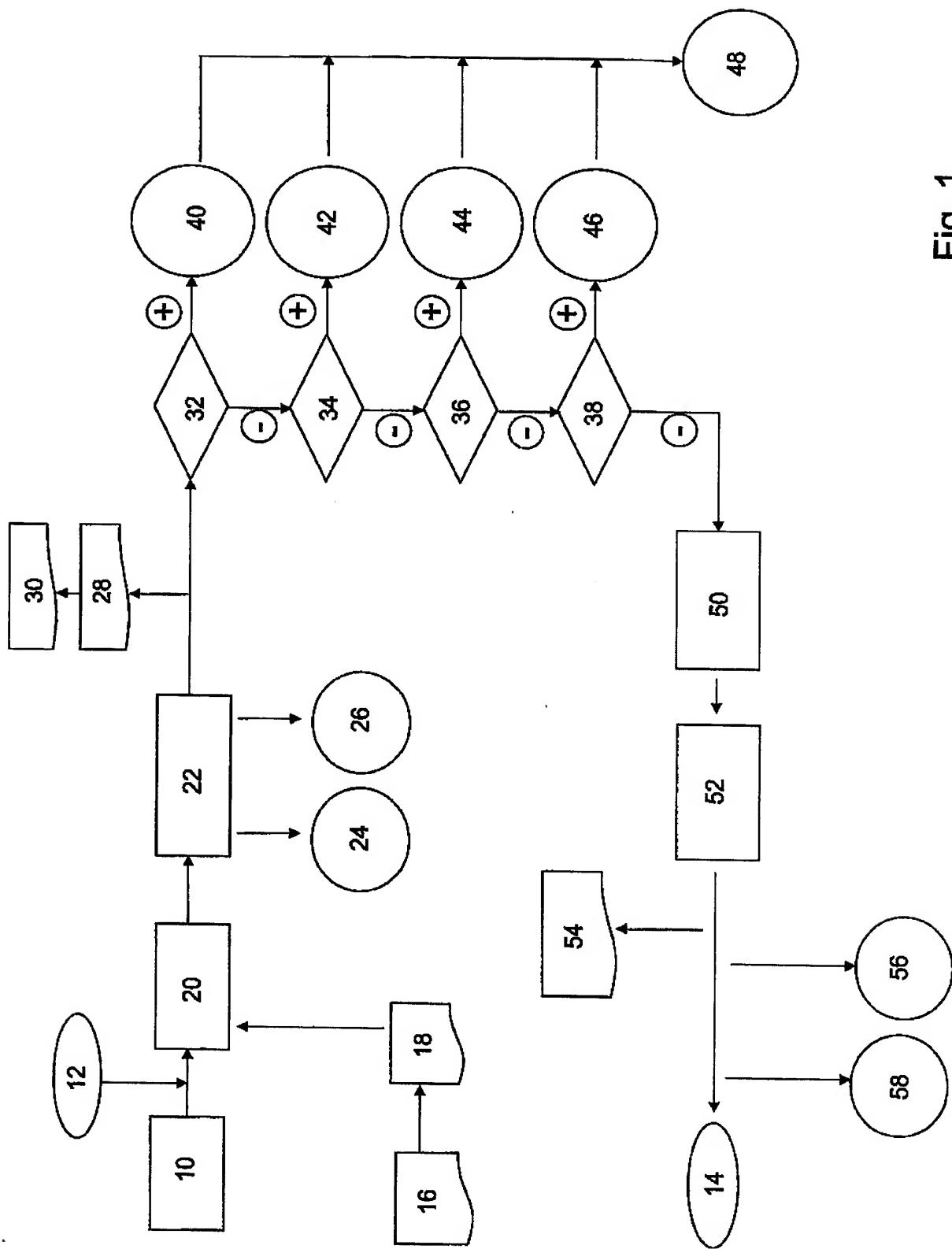

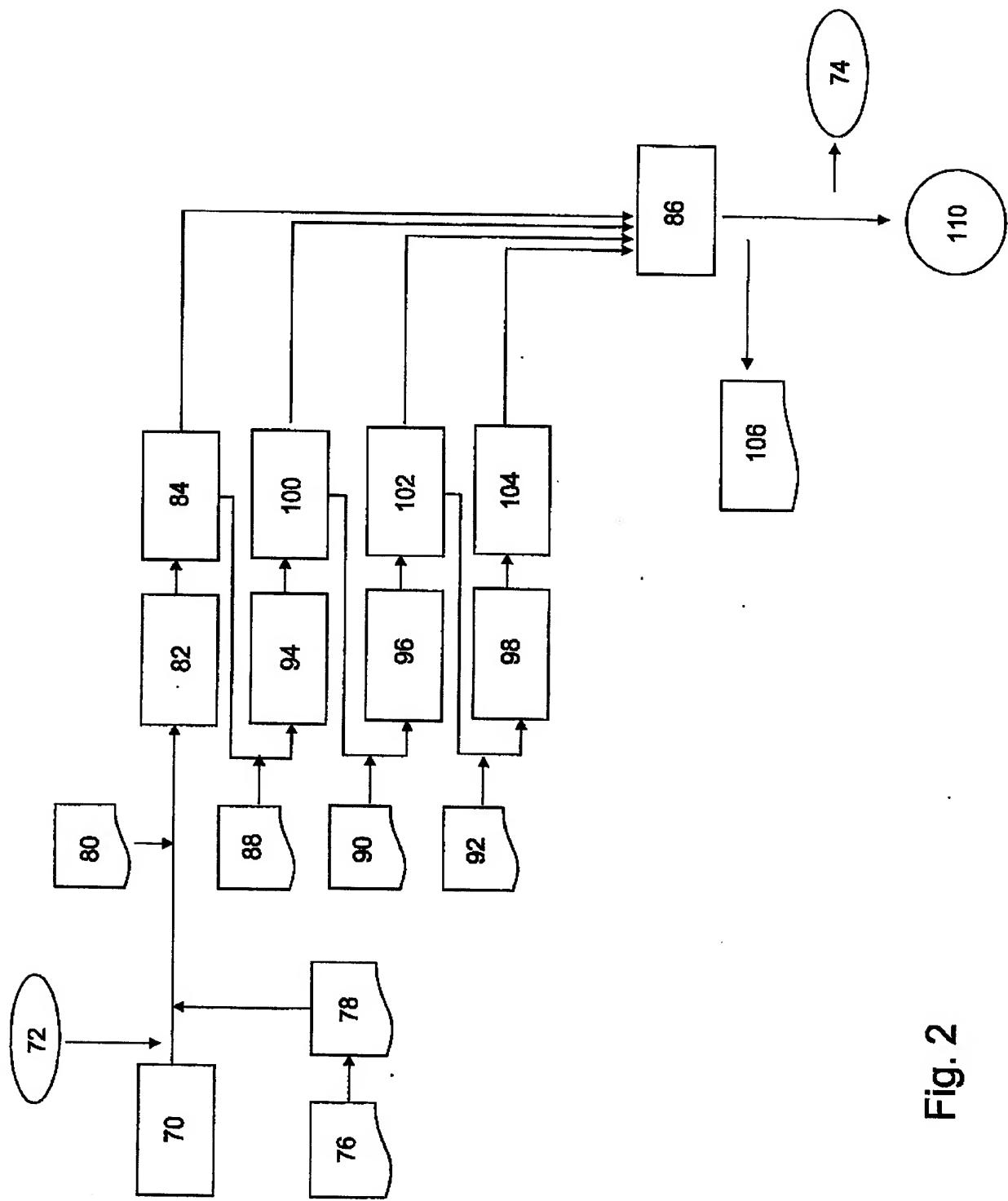

Fig. 2

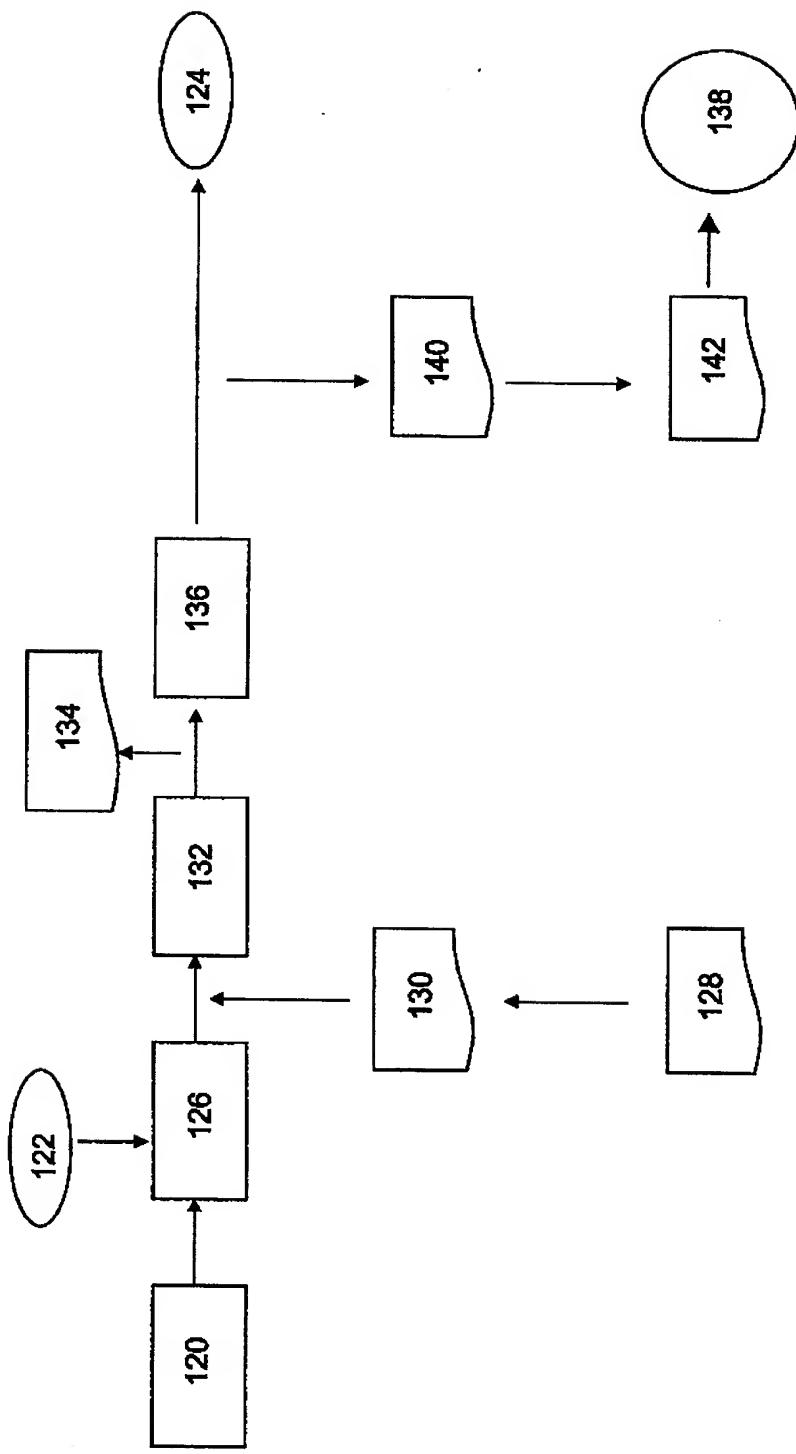

Fig. 3

Data Sheet	
ID	
Pictogram	Catheter - Implants Stoma - Wounds
Organ Function Profile	CNS Heart Blood Vessels Lung - Tracheal Bronchial Tract Kidneys - Urinary Tract Liver - Biliary Tract Gastrointestinal Tract Pancreas Genital System Blood - Coagulation Endocrine System Metabolic System Immunological System Peripheral Nervous System Skin - Mucous Membranes Skeleton - Muscles - Connective Tissue Eyes - Throat - Nose - Ears Teeth Status
Specials Risks	
Vaccination Status	
Blood Type	
Diagnoses	
Symptoms - Differential Diagnosis	
Current Diagnostics	
Operations - Interventions	
Current Therapy	
Social and Care Status	

Fig. 4

Data Sheet

<p>Organ Function Profile</p> <table border="1"> <tr> <td>CNS</td> <td>Lung - Tracheal Bronchial Tract</td> </tr> <tr> <td><u>Heart</u></td> <td><u>Blood Vessels</u></td> </tr> <tr> <td><u>Blood</u></td> <td>Lung - Tracheal Bronchial Tract</td> </tr> <tr> <td><u>Kidneys</u></td> <td><u>Urinary Tract</u></td> </tr> <tr> <td><u>Liver</u></td> <td><u>Biliary Tract</u></td> </tr> <tr> <td><u>Gastrointestinal Tract</u></td> <td><u>Pancreas</u></td> </tr> <tr> <td><u>Blood</u></td> <td><u>Genital System</u></td> </tr> <tr> <td><u>Coagulation</u></td> <td><u>Endocrine System</u></td> </tr> <tr> <td></td> <td><u>Metabolic System</u></td> </tr> <tr> <td></td> <td>Immunological System</td> </tr> <tr> <td></td> <td>Peripheral Nervous System</td> </tr> <tr> <td></td> <td>Skin - Mucous Membranes</td> </tr> <tr> <td></td> <td>Skeleton - Muscles - Connective Tissue</td> </tr> <tr> <td></td> <td>Eyes - Throat - Nose - Ears</td> </tr> <tr> <td></td> <td>Teeth Status.</td> </tr> </table>		CNS	Lung - Tracheal Bronchial Tract	<u>Heart</u>	<u>Blood Vessels</u>	<u>Blood</u>	Lung - Tracheal Bronchial Tract	<u>Kidneys</u>	<u>Urinary Tract</u>	<u>Liver</u>	<u>Biliary Tract</u>	<u>Gastrointestinal Tract</u>	<u>Pancreas</u>	<u>Blood</u>	<u>Genital System</u>	<u>Coagulation</u>	<u>Endocrine System</u>		<u>Metabolic System</u>		Immunological System		Peripheral Nervous System		Skin - Mucous Membranes		Skeleton - Muscles - Connective Tissue		Eyes - Throat - Nose - Ears		Teeth Status.
CNS	Lung - Tracheal Bronchial Tract																														
<u>Heart</u>	<u>Blood Vessels</u>																														
<u>Blood</u>	Lung - Tracheal Bronchial Tract																														
<u>Kidneys</u>	<u>Urinary Tract</u>																														
<u>Liver</u>	<u>Biliary Tract</u>																														
<u>Gastrointestinal Tract</u>	<u>Pancreas</u>																														
<u>Blood</u>	<u>Genital System</u>																														
<u>Coagulation</u>	<u>Endocrine System</u>																														
	<u>Metabolic System</u>																														
	Immunological System																														
	Peripheral Nervous System																														
	Skin - Mucous Membranes																														
	Skeleton - Muscles - Connective Tissue																														
	Eyes - Throat - Nose - Ears																														
	Teeth Status.																														
<p>Pictogram catheter - implants - stoma - wounds</p> 																															
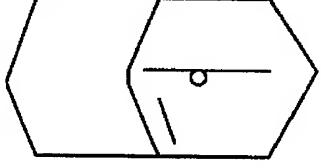

<p>ID</p> <p>DOE, JOSEPH 12/31/1925 1111 Main Street Main City 99999</p>	<p>Risk Profile</p> <p>anticoagulation allergic to penicilline</p>																														
<p>Vaccination Status</p> <p>tetanus until 2001</p>	<p>Blood Type</p> <p>O zero Rh positive</p>																														
<p>Diagnoses</p> <p>infrarenal abdominal aortic aneurysm (4.5 cm) compensated renal insufficiency diabetes mellitus type 2 hypertension peripheral occlusive arterial disease IIa right thigh absolute arrhythmia duodenal ulcer until 1977</p>	<p>Symptoms - Differential Diagnosis</p>																														
<p>Operations - Interventions</p> <p>Bassini hernia right 1959 cholecystectomy 1968 gastric resection 1977</p>	<p>Current Therapy</p> <p>digoxine 0.2 mg 1-0-0 phenprocoumone tablets 1-0-0</p>																														
<p>Social and Care Status</p> <p>living alone, no relatives no care</p>																															
<p>Current Diagnostics</p> <p>blood sugar quick/INR ultrasound control aortic aneurysm</p>																															

Fig. 5

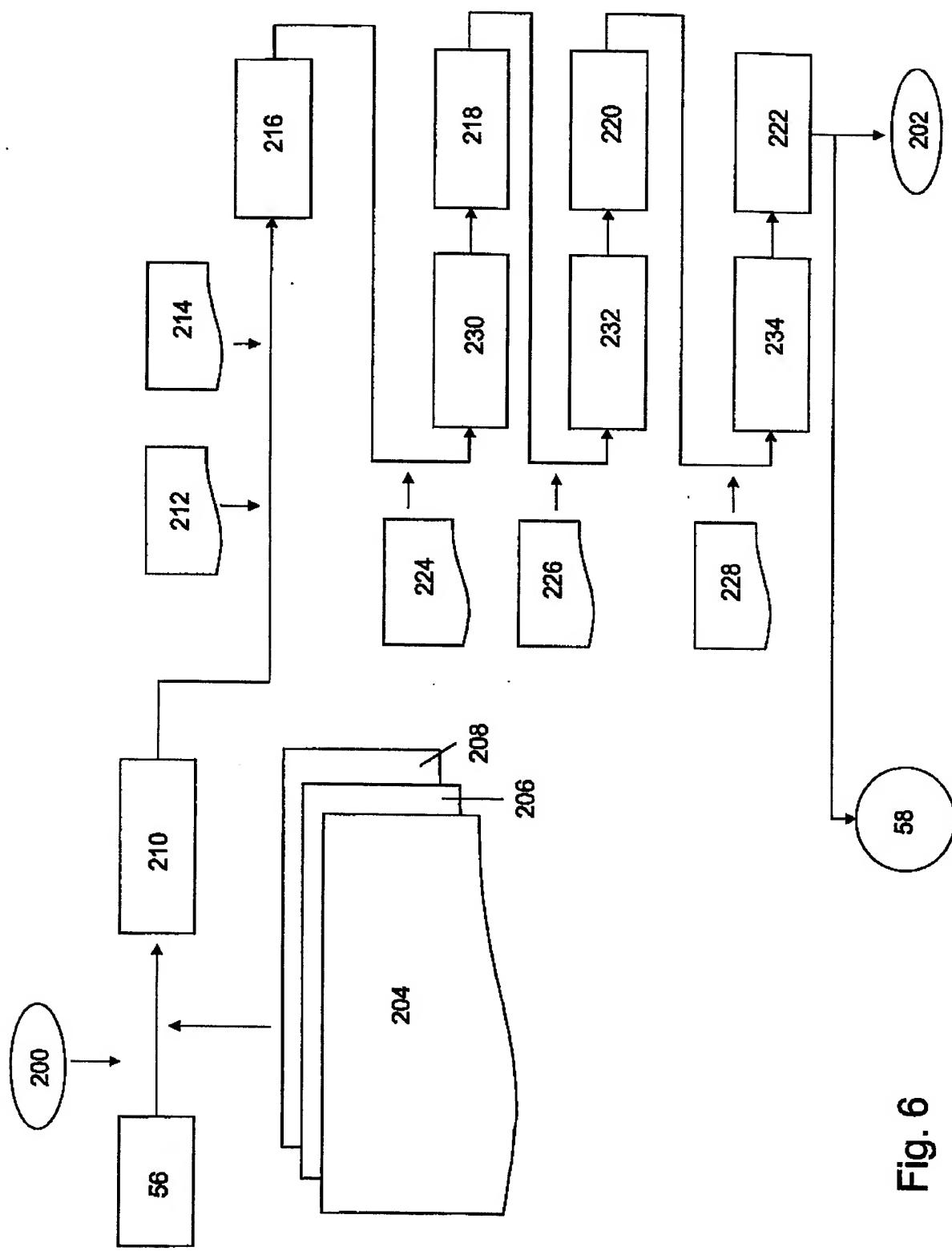

Fig. 6

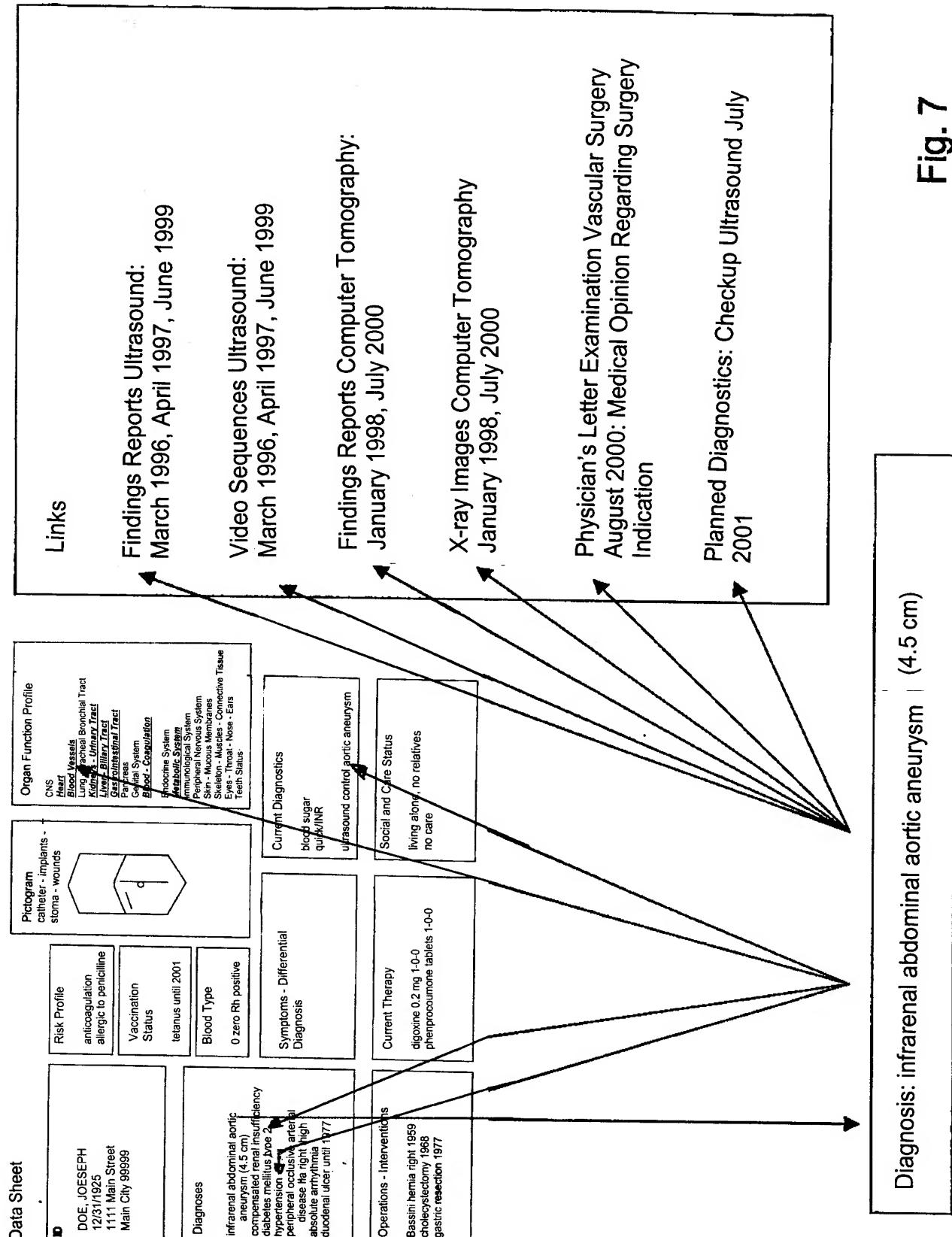

Fig. 7



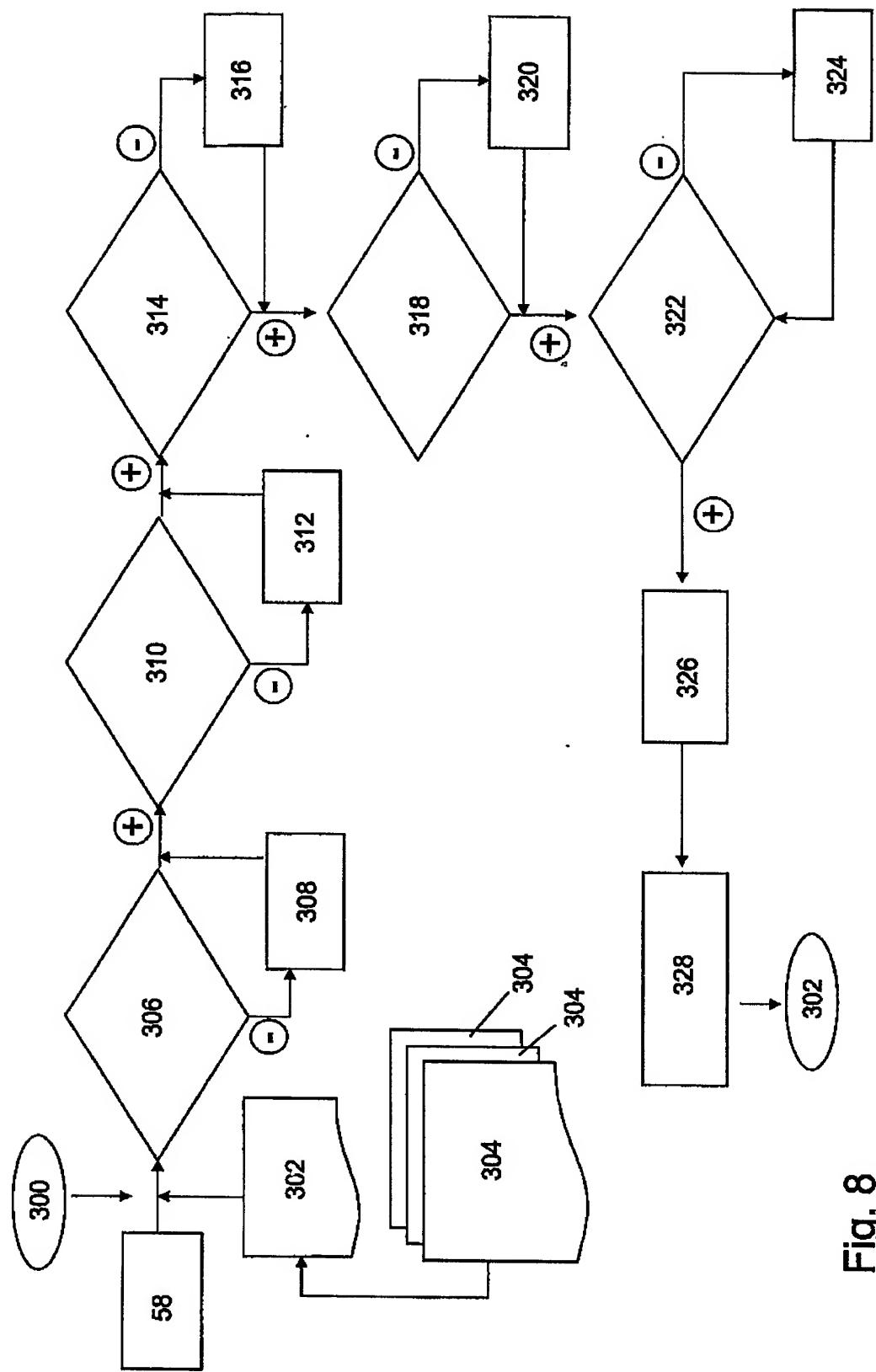

8
Fig.

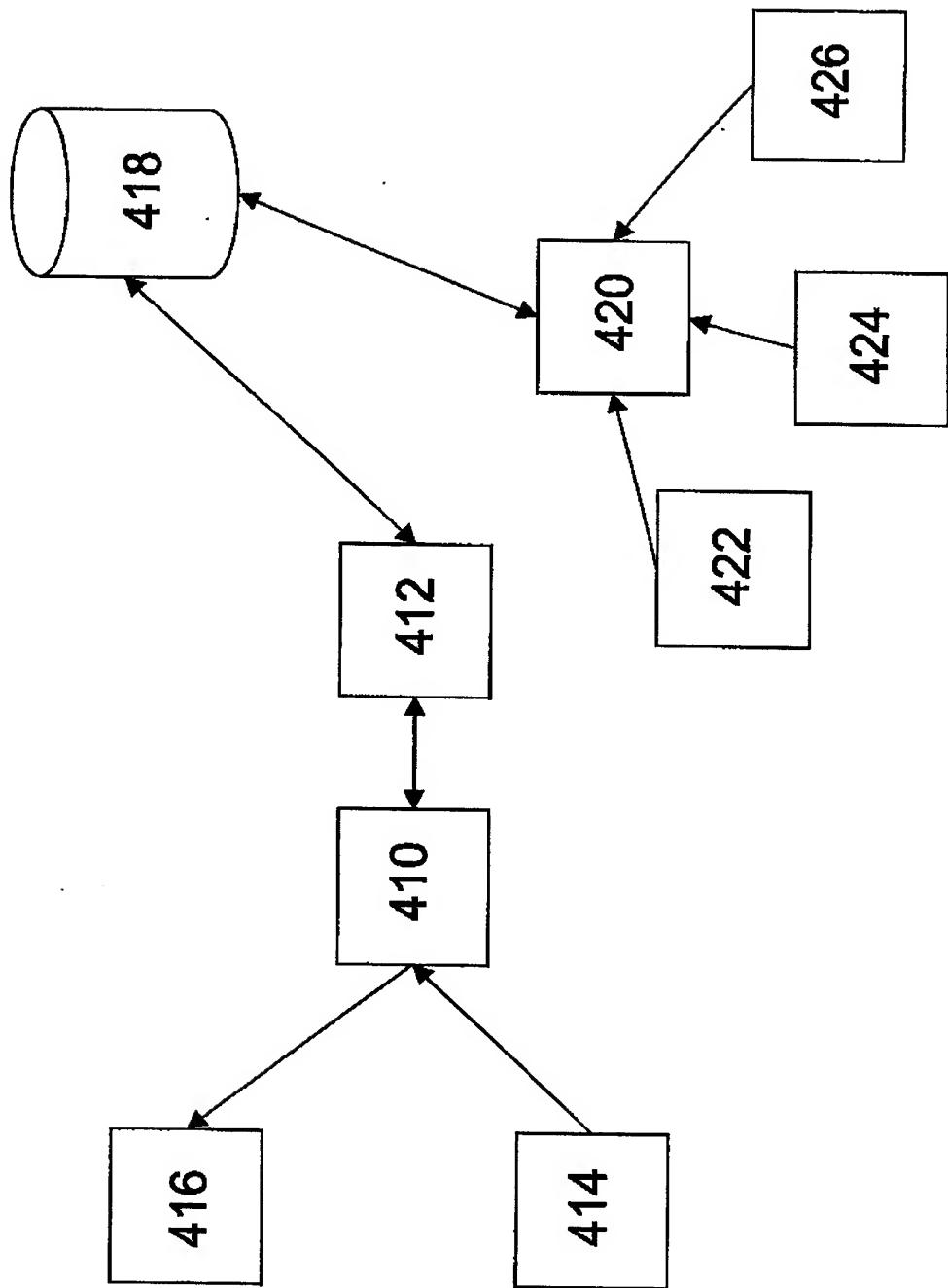

Fig. 9

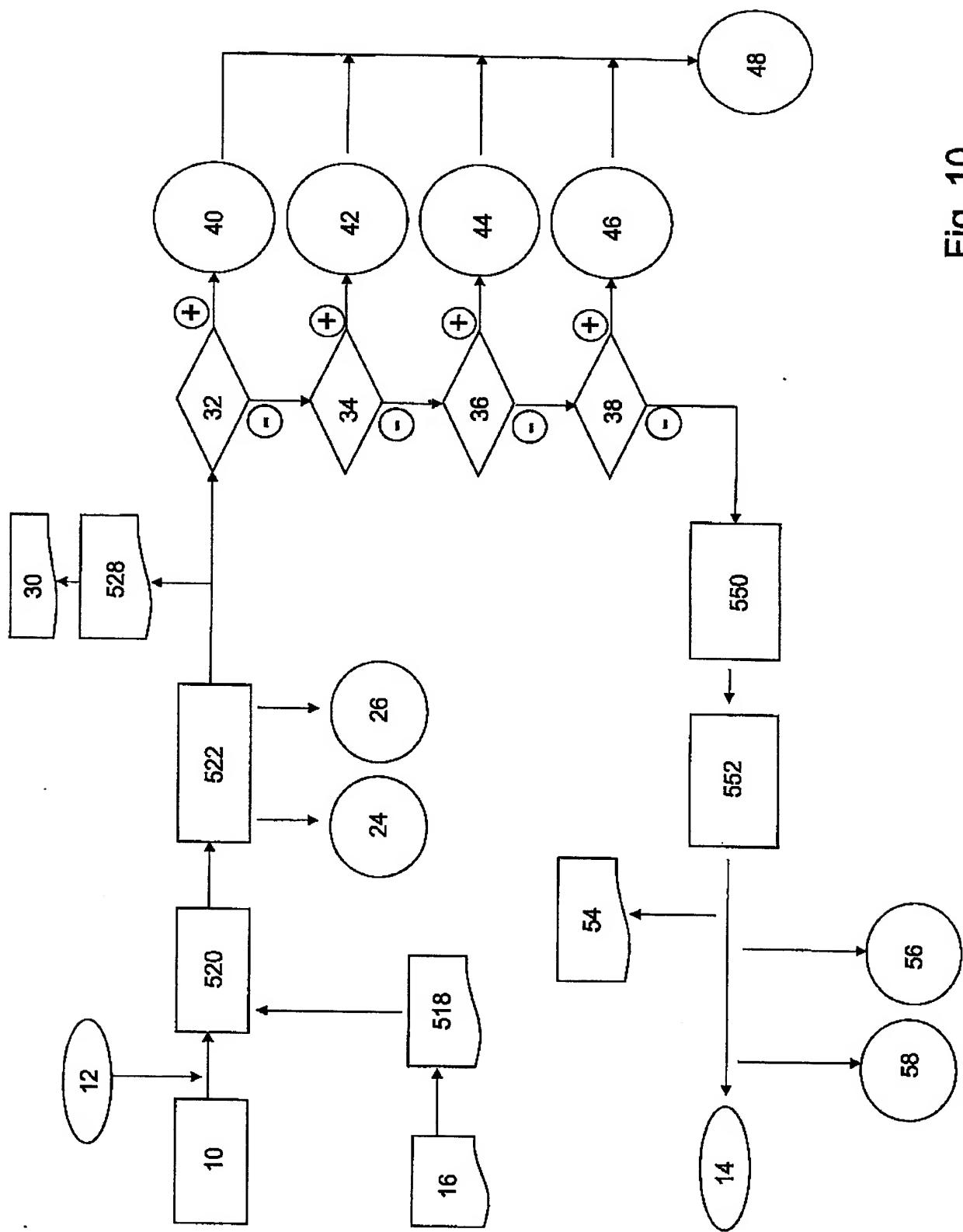

Fig. 10

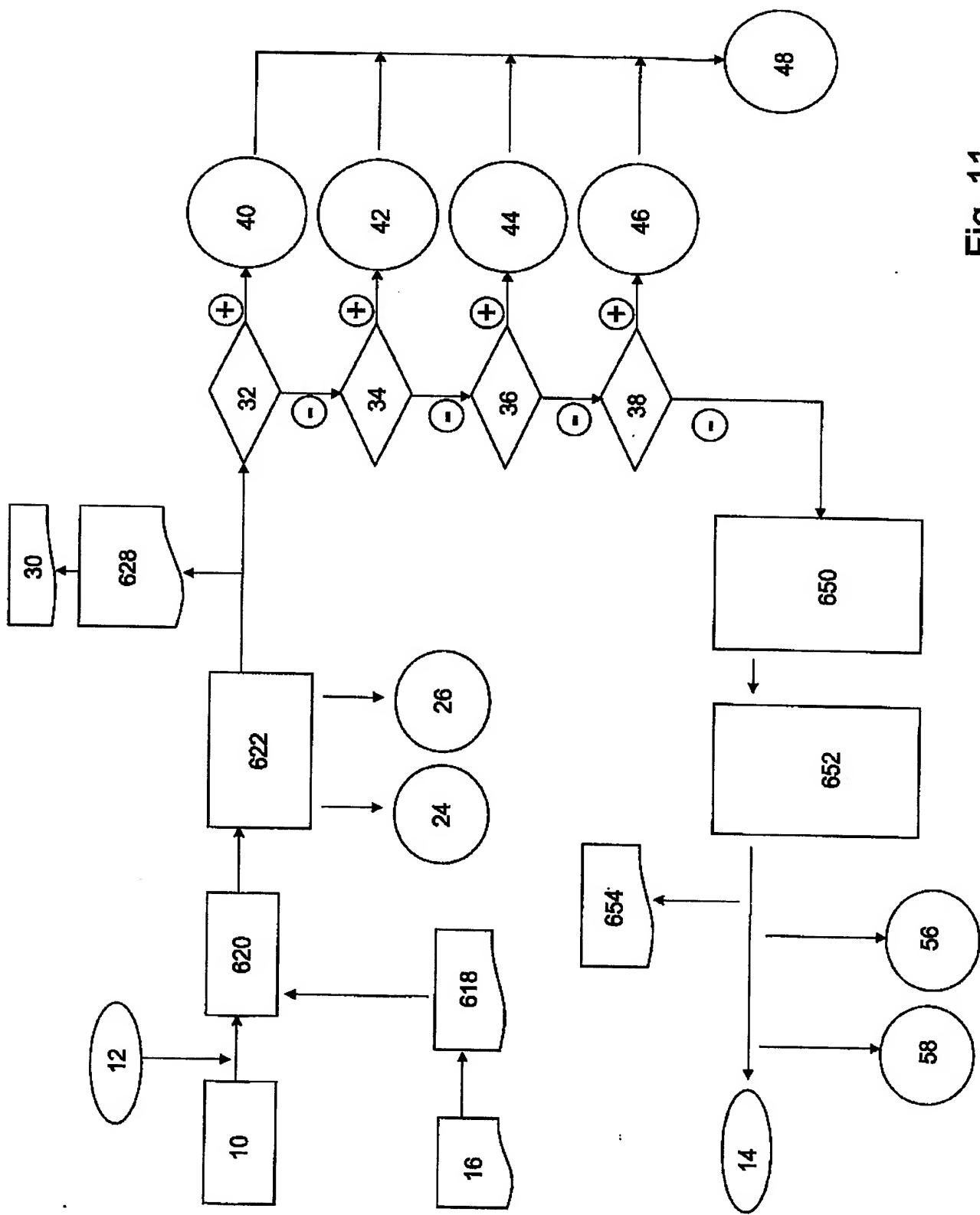

Fig. 11